

Delayed death in hanging – a rare case report

Khetre R R^{1*}, Bansude M E², Dode C R³, Umbare R B⁴, Chormale D S⁵

^{1,2}Assistant Professor, ³Professor & Head, ^{4,5}Junior Resident, Department of FMT, Government Medical College, Latur, Maharashtra, INDIA.

Email: radheyakhetre@yahoo.in

Abstract

Hanging is very common mode of suicide particularly in young adults. Its incidence in India is approximately 25% of total cases of suicide. It is a painless method of committing suicide and death is instantaneous. However, a few cases have been reported in literature in which death has occurred after certain period of time or patient has survived after prolonged resuscitative measures. Here we present two cases of delayed deaths in hanging with the victims eventually succumbing to one or more of the fatal complications after surviving for different time duration.

Keywords: Hanging, delayed, death.

*Address for Correspondence:

Dr. Khetre R R, Assistant Professor, Department of FMT, Government Medical College, Latur, Maharashtra, INDIA.

Email: radheyakhetre@yahoo.in

Received Date: 24/04/2018 Accepted Date: 01/06/2018

Access this article online

Quick Response Code:



Website:

www.statperson.com

Volume 8
Issue 3

INTRODUCTION

Hanging is one of the most common methods of suicide in India¹. Its incidence in India is approximately 25% of total cases of suicide². Only few persons survive this episode, if rescued promptly and usually die at later stage, which more precisely can be called delayed hanging death³. However, a few cases have been reported in literature in which death has occurred after certain period of time or patient has survived after prolonged resuscitative measures¹. Here we present two cases of delayed deaths in hanging with the victims eventually succumbing to one or more of the fatal complications after surviving for different time duration.

CASE REPORTS

Case 1: An 18 year old unmarried female brought to the Government Medical College and Hospital, Latur, Maharashtra, India by her relatives with alleged history of suicidal hanging by a rope to a hook of roof. She was immediately rescued by her brother and admitted in an unconscious state with SPO₂ 48%. She was immediately

intubated and shifted to ICU and put on mechanical ventilator. In spite of aggressive treatment, her condition was get worsened. She remained unconscious throughout the admission period and died after 7 days. Medico-legal postmortem examination was conducted and findings were, ligature mark (pressure abrasion) present around the neck above the level of thyroid cartilage, going upwards and backwards encircling the neck except over the nape of neck, dark brown to black scab in situ with peripheral shedding. Brain was oedematous. Both lungs were oedematous. Histopathology of brain showed hypoxic brain damage and that of lungs showed pulmonary oedema with consolidation.

Case 2: A 30 year old married female brought to the Government Medical College and Hospital, Latur, Maharashtra, India by her relatives with alleged history of suicidal hanging by a nylon rope to a hook of roof. She was immediately rescued by her husband and admitted in an unconscious state with frothing. She was immediately intubated and shifted to ICU and put on mechanical ventilator. MRI findings were suggestive of hypoxic encephalopathy. In spite of aggressive treatment, her condition was get worsened. She remained unconscious throughout the admission period and died after 11 days. Medico-legal postmortem examination was conducted and findings were, ligature mark (pressure abrasion) present around the neck above the level of thyroid cartilage, going upwards and backwards encircling the neck except over the nape of neck, black scab in situ with peripheral shedding. Brain was oedematous. Both lungs were oedematous. Histopathology of brain showed ischemic brain damage and that of lungs showed pulmonary oedema with pneumonia.



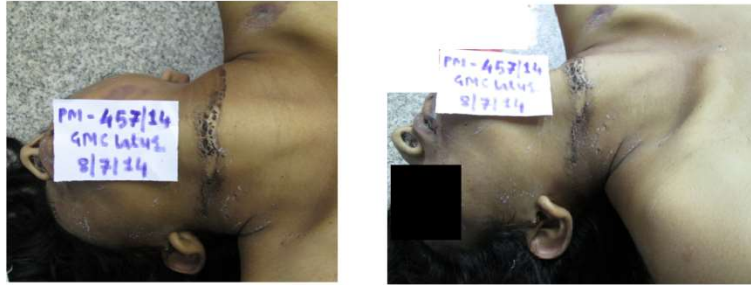

Image: Showing ligature mark over neck with black scab and partial shedding.

DISCUSSION

The brain cannot withstand lack of oxygen for a period exceeding five minutes, beyond which permanent cerebral damage results⁴. The clinical features of a patient of hanging involve respiratory and central nervous system. The common respiratory signs are respiratory distress, hypoxia, pulmonary edema etc; and signs related to central nervous system are like restlessness, unconsciousness, muscular rigidity, convulsions, amnesia, hemiplegia etc⁵. Very rarely the victims of hanging survive after prolonged period of unconsciousness. Delayed death occur due to aspiration pneumonia, infections, oedema of lungs, oedema of larynx, hypoxic encephalopathy, infarction of brain, abscess of brain, cerebral softening⁶. Hocking (1961) reported a case of man who died 7 days after hanging. Death was due to complications arising from fracture of the larynx sustained during an attempt⁴. Aggarwal *et al* reported a case of 20 year old female who survived for 9 days after hanging, remaining unconscious throughout in the hospital and died due to cerebral damage caused by cerebral anoxia¹. Kumar RR and Punitha R reported three cases of delayed deaths due to suicidal hanging with the victims eventually succumbing to one or more of the fatal complications after surviving for different time duration ranging from 36 hours to 6 days. Causes of death were various complications i.e. hypoxic encephalopathy with pulmonary oedema, pulmonary oedema with haemorrhage and hypoxic encephalopathy with aspiration pneumonia⁷. Nitin MD *et al* reported three cases of delayed deaths due to suicidal hanging. A 43 year old woman survived 9 months after hanging with mechanical ventilator support. She was clinically diagnosed to have suffered from hypoxic ischemic encephalopathy and severe bronchospasm due to partial hanging. She was on mechanical ventilator for 9 months. On the day of her death, she suffered from refractory hypotension with severe bronchospasm along with excessive tracheobronchial secretions. A 23 year old girl survived 48 hours after partial hanging and died as a result of hypotension and pulmonary oedema. A 55 year old woman survived 24 hours after attempted suicidal

hanging and succumbed to cerebral hypoxia⁵. Maxeiner H reported six cases of suicide by hanging with delayed death with survival times lay between 18 hours to 4 days. In two cases intravital vertebral death occurred. In other cases death was due indirectly to hypoxic brain damage which had led to greater or lesser extent to elective parenchymal necrosis⁸. Bhoi SB *et al* reported a case of 18 year old female who survived for 7 days after hanging and remained unconscious throughout in the hospital and died due to cerebral damage caused by cerebral anoxia⁹. Virendra Kumar reported a case of 33 year old Indian lady who survived 15 hours after hanging and died due to hypoxic encephalopathy due to neck compression³. Hausmann and Betz reported a case of delayed death 4 days after attempted suicide by hanging where the individual was conscious and showed no neurological abnormalities. The cause of death was a cerebral infarction following a traumatic thrombosis of the sub totally ruptured carotid arteries¹⁰. Vaghela DR and Patel PR reported a case of suicidal attempt by hanging who survived for 36 days and died due to irreversible brain damage and respiratory arrest¹¹. Verma SK and Agarwal BB reported a case of an adult male survived for 39 days after he was accidentally hanged while helping passengers trapped in the lift of an outpatient department in a teaching hospital¹². Fremington K. Marak and R. Balaraman reported a case of an 18-year-old unmarried girl who attempted suicide by hanging who survived for 28 days and remained unconscious till death¹³. Venkatesaprasanna J *et al* reported a case of female survived for 28 days after suicidal attempt by hanging and died due to irreversible brain damage and respiratory arrest¹⁴. Here we discussed two cases of suicidal hanging which were succumbed to death after variable durations ranging from 7 days to 11 days. Causes of death were various complications following hanging. Both cases were females, hospitalized in an unconscious state and remained unconscious till death. Pulmonary oedema was common finding. Pulmonary oedema one of the most common complications occurs in patients immediately following their rescue from acute airway obstruction or suicidal hanging². The pathophysiology of type I post-

obstructive pulmonary oedema as in post hanging is thought to be influenced by both hydrostatic forces and increased permeability of alveolar epithelium following sudden upper airway obstruction¹⁵. Pulmonary capillary membrane damage leads to increased capillary permeability, hyperemia in lungs due to abrupt fall in intrapulmonary pressure following sudden removal of airway obstruction and pulmonary vasoconstriction mediated by vasoactive substances like histamine, serotonin and kinins; release of which is triggered by cerebral hypoxia¹⁶. Hypoxic ischemic encephalopathy is an important complication in a patient who survives an attempt of hanging. Hypoxic brain injury of global cerebral ischemia occurs due to reduced cerebral blood flow over the entire brain. At the time of hanging, oxygen supply is decreased to brain because of pressure on carotids, severe enough to damage brain cell. This hypoxia ultimately leads to encephalopathy. Necrosis of brain cells leads to inflammatory reactions, which ultimately causes swelling and oedema. Brain oedema together with postural lung congestion and infection leads to respiratory failure¹⁴. This is consistent with our findings. So, hypoxic encephalopathy and pulmonary oedema are the most common complications. Delayed death can occur any time following hanging.

CONCLUSION

In spite of all measures, delayed death must be anticipated in all cases of hanging as there is no predictable of fixed time duration that can be used as framework to say with certainty that patient is '*out of danger*'.

REFERENCES

1. Aggarwal NK, Kishore U, Agarwal BB. Hanging-delayed death (a rare Phenomenon). Med Sci Law. 2000 Jul; 40:270-2.
2. Kumar M, Mandhyan R, Shukla U, Kumar A, Rautela RS. Delayed pulmonary oedema following attempted suicidal hanging- a case report. Indian J Anaesth. 2009 Jun; 53(3): 355-7.
3. Kumar V. Delayed hanging death: a case report. J Pak Med Assoc. 2007 Jan; 57(1): 39-41.
4. Guharaj PV. Forensic Medicine. 2nd ed, Hyderabad: Hyderabad University Press; 2009, p. 177.
5. Nithin MD, Manjulatha B, Pramod Kumar GN, Sameer S (2011) Delayed Death in Hanging. J Forensic Res S1:001. doi:10.4172/2157-7145.
6. Vander KL, Wolfe R. The emergency department management of near hanging victims. J Emerg Med. 1994; 12: 285-92.
7. Kumar RR, Punitha R. Delayed causes of death in hanging: an autopsy study. J Punjab Acad Forensic Med Toxicol. 2014, 14(1):32-35.
8. Maxeiner H. Delayed death following strangulation (hanging). Arch Kriminol 1987; 180:161-71.
9. Bhoi SB, Tumram NK, Shinde DK, Chandekar KS. Delayed death after attempted suicide by hanging. J Punjab Acad Forensic Med Toxicol. 2013, 13(2):86-87.
10. Hausmann R, Betz P. Delayed death after attempted suicide by hanging. Int J Legal Med. 1997; 110(3): 164-6.
11. Vaghela DR, Patel PR. Late death in case of hanging- a case report. Anil Aggrawal's Internet Journal of Forensic Medicine and Toxicology. 2009; Vol. 10, No.1 (January-June 2009).
12. Verma SK, Agarwal BB. Accidental hanging with delayed death in a lift. Med Sci Law. 1999; 39(4): 342-4.
13. Fremington K, Marak & R. Balaraman. Delayed death in hanging. J Indian Acad Forensic Med. 2008; 30(3): 149-150.
14. Venkatesaprasanna J, Parmar P, Balaraman R. Delayed death after survival period of 28 days in case of hanging- a rare case report. IJMPS. 2012; 3(4): 23-6.
15. Fremont RD, Kallet RH, Matthay MA, Ware LB. Post obstructive pulmonary oedema: a case for hydrostatic mechanisms. Chest 2007; 131:1742-6.
16. Oswalt CE, Gates GA, Holmstrom MG. Pulmonary oedema as complication of acute airway obstruction. JAMA. 1997; 238: 1833-5.

Source of Support: None Declared
Conflict of Interest: None Declared